

#### Huck Finn's treatment for warts was:

A. Place your hand in water that has collected in a tree stump, say an incantation, and walk away quickly and silently.

B. Cut the wart and apply the blood to a property it around a bury

graveyard at midnight and movem your cat at any ghosts who are there and say an incantation.





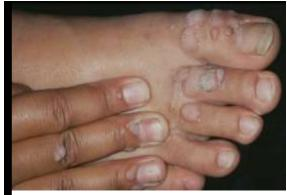

Human papilloma virus (HPV) ... warts

#### What do we know about warts?

- · Human papilloma virus affects only humans.
- Infects only epithelial surfaces of skin and mucous membranes.
- · Transmission from other humans or autoinoculation.
- >150 subtypes. Some are carcinogenic.
- · Typing not used clinically.

## **Treatment of Warts**

- Most warts will generally resolve with no treatment except for genital warts
- · Don't cause pain.
- · Takes time.
- · Many treatments
- · Wart is gone when normal skin lines re-appear
- I treat for 2 weeks to 2 months after wart is clinically clear

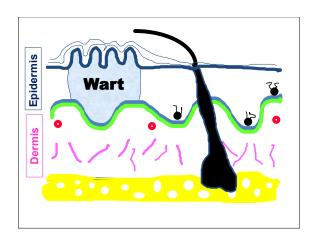



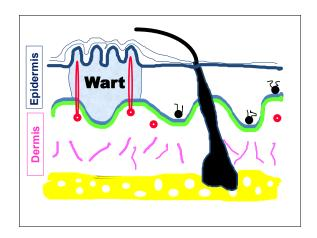

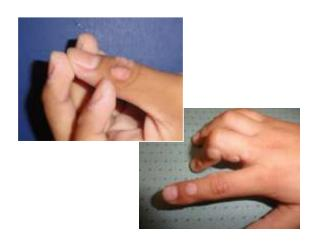

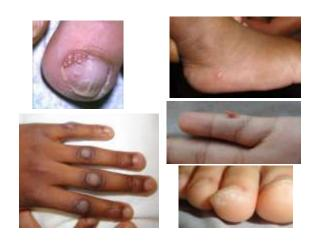

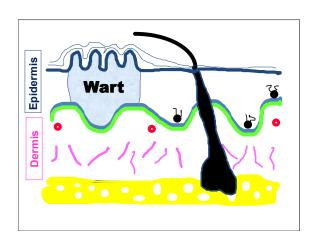

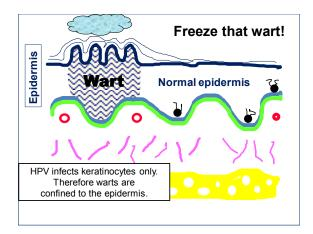

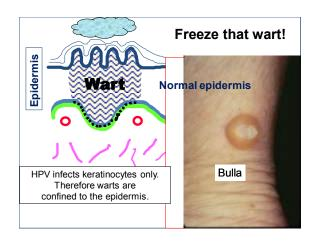

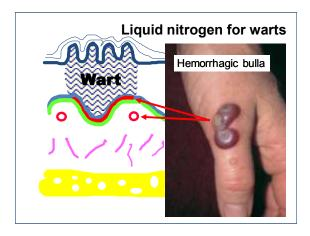

# Three ways to treat warts

<b>Destructive</b>	<u>Immunologic</u>	<b>Cytotoxic</b>
Liquid nitrogen	Imiquimod	Podophyllin
Salicylic acid	Time	Bleomycin
Cantharidin	Tretinoin (Retin-A)?	5-fluorouracil
Duct tape?	Interferon injections	
Electrodesiccation	Candida antigen	

Curettage DPCP
Laser ablation Antiretrovirals

Surgery Therapeutic vaccine?

# Liquid nitrogen

- -197°C
- · Spray canisters cost about \$600.
- Must have a Dewar tank and delivery service.
- Goal is to achieve clinical or subclinical blister at base of epidermis.
- Painful (threshold roughly 9-10yo).
- · Tips with different apertures. I use C-tip.
- Tips: otic speculum (ear gizmos) for more precise spray. Styrofoam cups: cotton swabs or forceps technique.
- · Can depigment darker skin.
- · I have no faith in OTC cold sprays.



## Filiform Warts of Face & Head

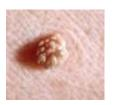

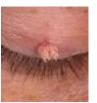

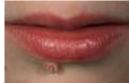

## **Duct tape**

- · Cut duct tape to size of wart.
- Apply and leave on for 6 days
- · Remove for one day. Pare down the wart.
- · Reapply on day 7.
- Repeat weekly for 4 weeks.



## Salicylic acid

- · Cochrane Collaboration
- "Corn & callus remover"
- Plaster 40%
  - Mediplast, Occlusal HP

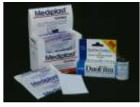

- · Solution of salicylic acid 17%
  - DuoFilm, Compound W, Occlusal HP
- · Apply after wart has been wet (eg, in shower).
- · Apply every other night.
- Pare or file (at home) twice monthly (after soaking).

# Imiquimod 5% cream

- · Approved for genital & perianal warts.
- Local upregulation of interferon-y
- Limited efficacy on keratinized skin unless surface has been disrupted.
- Insurance challenges (unless specifically for genital or perianal warts).
- · "single-use sachets"
- · Different application regimens.
- Aldara 5% and Zyclara 3.75%



# **Podophyllin**



- · Crude extract derived from mayapple, Podophyllum.
- Podophyllin in office use only.
- · Podophyllotoxin (Condylox gel or solution) for home.
- Etoposide, VP16 is purified/semi-synthesized version.
- · Approved for genital warts.
- Easy to use and reduces clinic visits. Costs about \$120.
- Occasionally use as part of regimen for facial flat warts

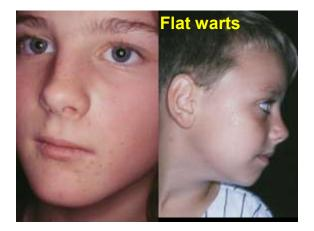



## **Flat Warts**



- Flat papules, subtle, skin-colored, often whitish
- · 1-3 mm in diameter
- · Sharply demarcated. Linear autoinoculation.
- · Face or dorsum of hands in young people.
- Care with shaving (face or legs)
- · Tretinoin, salicylic acid
- Imiguimod
- · Avoid LN2. cantharidin

# **Periungual warts**

- Easily spread by picking, clipping, or biting.
- · Salicylic acid.
- · Cantharidin/Cantharone.
- · Requires occasional paring.

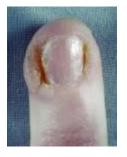

## **Plantar Warts**

- · Pressure points on plantar surface.
- · Often tender, sometimes painful.
- Might not be a wart if on 2<sup>nd</sup> or 3<sup>rd</sup> metatarsal head.
- Multiple warts may coalesce into large mosaic plaques.
- May be confused with callus trim surface to expose thrombotic capillaries
- A proper freeze (enough to produce a blister) will make it painful to walk.
- Salicylic acid and paring!!



#### **Perianal warts**

- · Confirm that they are warts.
- Consider transmission dynamics & act accordingly.
- If suspicion of internal involvement, consult surgeon.
- Treat with topicals: imiquimod or podophyllotoxin at home.
- · Podophyllin at office.
- · LN2 in older children.
- No other destructive treatments. Sometimes excision. cantharidin, salicylic acid, duct tape, etc.

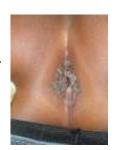

#### **MOLLUSCUM CONTAGIOSUM**

- Solitary or multiple grouped, discrete, dome-shaped papules
- Waxy, flesh-colored, whitish to pink
- Umbilicated with white, curd-like central core

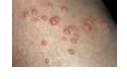

# Molluscum contagiosum

- · Treat or not treat?
- If immunocompetent, destruction techniques work:
  - Simply nicking the surface with 30g needle
  - · Comedo extractor
  - Cantharidin
  - · Liquid nitrogen
  - · Salicylic acid
  - Imiquimod
  - Tretinoin

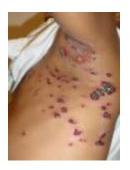

# Molluscum contagiosum

- Umbiliciated dell not always.
- · Molluscum dermatitis.
- · Fomites? Don't share towels.
- · Do the math.





